

A Bilateral Lower Limb Deep Ven Thrombosis in A Ckd Patient Post Prophylacted Dialysis Patient

Mohammad Abu-Jeyyab^{1*}, Omar Yousef¹, Mohammad Al-Jafari¹, Mutayam Abu-Qudairi¹, Ammar Al-Titi¹, Mohammad Al-share², Mohammad Almusedien¹

¹School of Medicine, Mutah University, Al-Karak, Jordan.

²General Surgery Department, Al-Basheer Hospital, Jordan.

***Corresponding Author:** Mohammad Abu-Jeyyab, School of Medicine, Mutah University, AlKarak, Jordan.

Received Date: 17 October 2022; **Accepted Date:** 28 October 2022; **Published date:** 21 November 2022.

Citation: Md. Abu-Jeyyab, O. Yousef, Md. Al-Jafari, M. Abu-Qudairi, A. Al-Titi, Md. Al-share, Md. Almusedien, (2022). A Bilateral Lower Limb Deep Ven Thrombosis in A Ckd Patient Post-Prophylacted Dialysis Patient. Journal of Surgery and Postoperative Care. 1(1). DOI: 10.58489/ 2836-8657/001

Copyright: © 2022 Md. Abu-Jeyyab, this is an open-access article distributed under the Creative Commons Attribution License, which permits unrestricted use, distribution, and reproduction in any medium, provided the original work is properly cited.

Abstract

The lower extremity Deep vein thrombosis is a disorder caused by blood stasis in the veins of the lower limbs. It is a prevalent ailment in middle-aged and elderly people. It is more prevalent in males, as previously said, although it is still common in girls. Furthermore, it is often linked to immobility and cardiac illnesses such as heart failure and atrial fibrillation.

Deep vein thrombosis is infrequently bilateral, and instances in youngsters are recorded in disorders such as May-Thurner syndrome. Based on the history, examination, and lower limb doppler US, the diagnosis is clearly confirmed. This study aims to look at a 78-year-old female patient who has bilateral deep vein thrombosis. The presentation will be shown, and the risk factors for her disease will be discussed.

Keywords: thrombosis, Bilateral, lower limb, doppler ultrasound.

Introduction

Thrombosis is described as the forming of a blood clot in a blood artery, which obstructs the flow of blood toward peripheral tissues and causes blood to flow too sluggish through veins. Bilateral deep venous thrombosis (DVT) is a disorder in which a blood clot develops in both legs' deep veins. This causes leg discomfort, swelling, and redness, as well as edema, the most particular sign of DVT [1].

DVT is the third most cause of mortality in the world, and it can cause catastrophic consequences such as pulmonary embolism, which occurs when the clot detaches and goes to the lungs, obstructing one of the pulmonary arteries. The femoral and iliac veins are the most commonly implicated veins by DVT; however, arm veins, mesenteric veins, and cerebral veins can also be involved [2,3].

We present a case of a 78-year-old female patient with chronic kidney disease which was superimposed by an acute kidney injury and was admitted for the bilateral deep vein thrombosis.

Case presentation

A 79 years old female patient, who is a known case of hypertension, heart failure, ischemic heart disease, atrial fibrillation, dyslipidemia, and chronic kidney disease which may be complicated by acute kidney injury suggested by patient symptoms, presented to the emergency department complaining of exacerbating bilateral lower limb edema which complicated by multiple ulcers for more than eight-month. The patient is also anuric. The patient is smoking-free and is on furosemide 40mg, Bisoprolol 5mg, and Valsartan 80mg.

The patient is on Digoxin for heart failure and atorvastatin for dyslipidemia. By clinical examination, the patient looks well, conscious, oriented, Alert, and bedridden. Vital signs are normal. By inspection, there is symmetrical leg swelling, erythema, and multiple ulcers. On palpation, the edema is pitting, and tenderness occurred by touching the swollen legs.



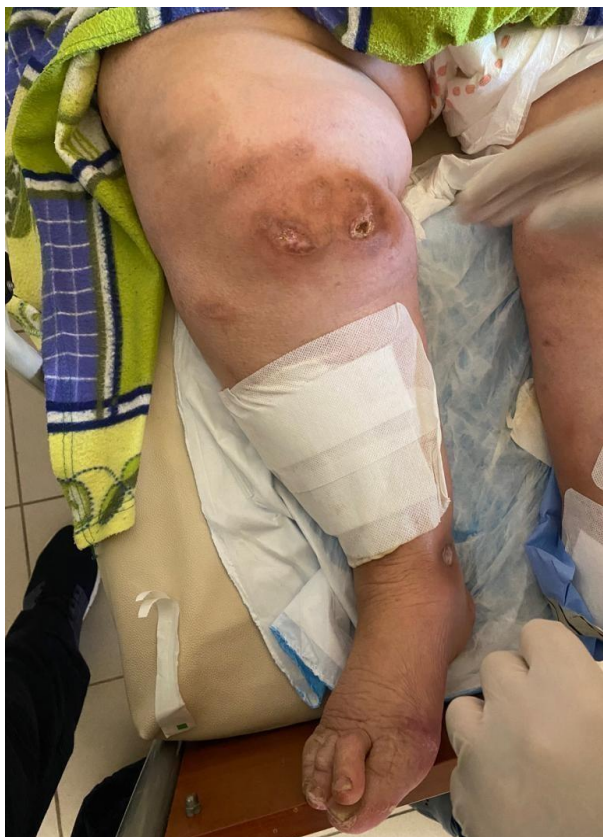

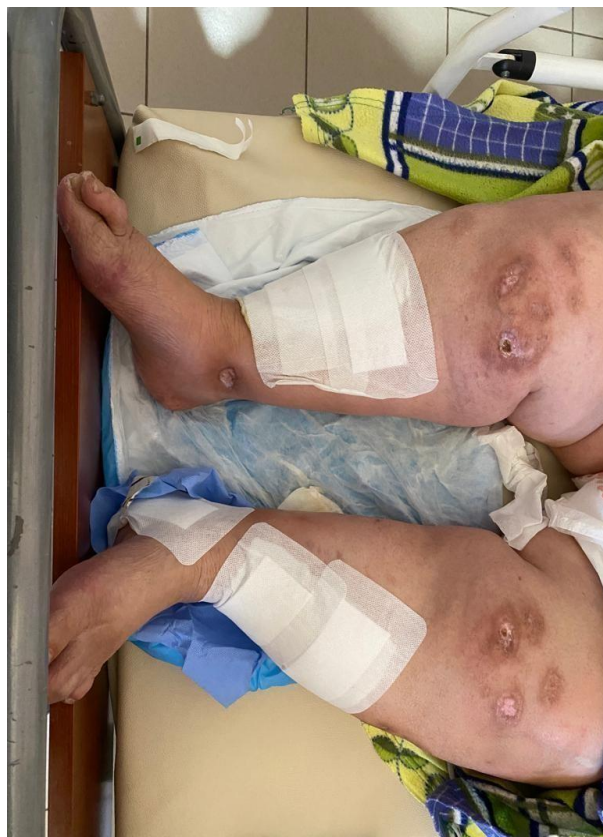

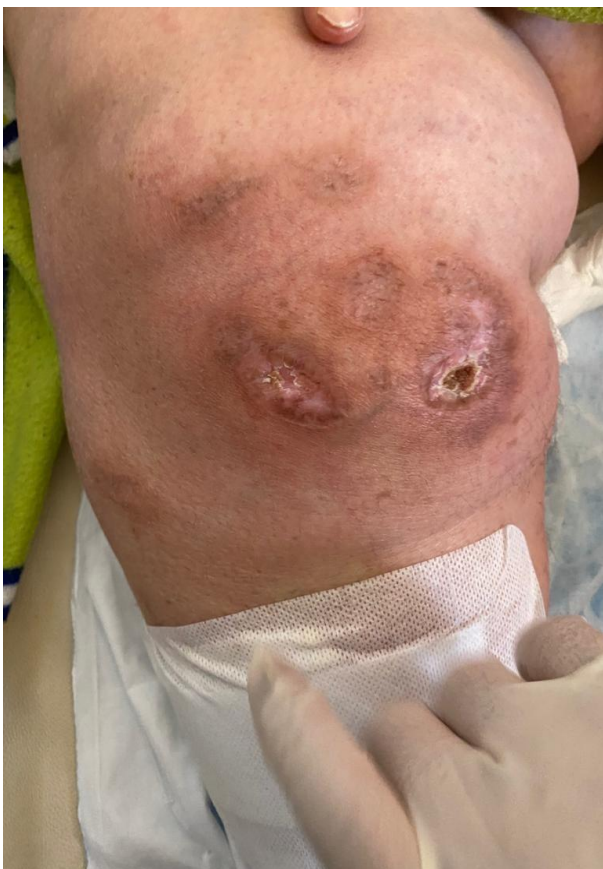

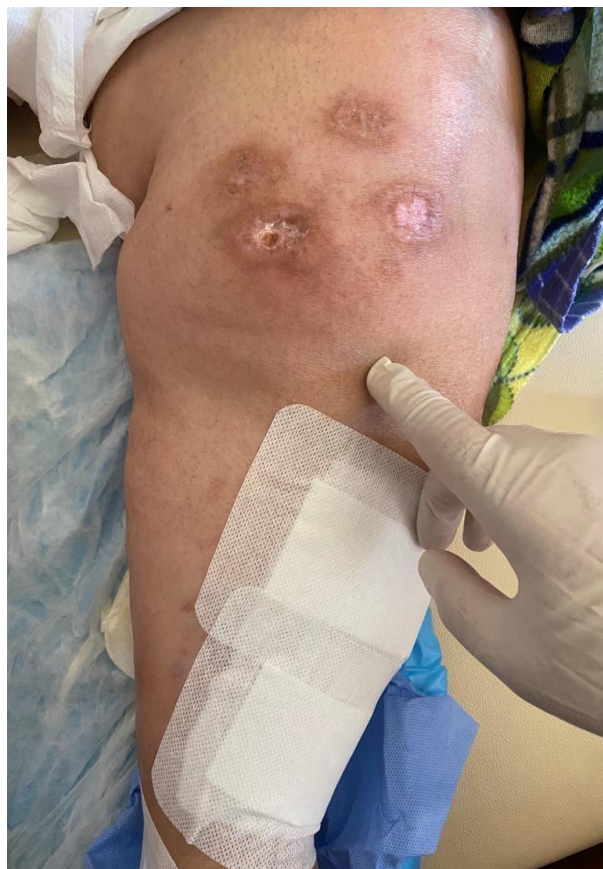

Investigations

In this study, we have a case of 78 years old female patient with CKD superimposed by AKI who is diagnosed with bilateral deep vein thrombosis

Bilateral lower limb venous duplex showed both common femoral veins and popliteal appear noncompressible with echogenic content. D dimer is elevated.

ECG showed broad monophasic R wave in lateral leads (I, aVL, V5-6) which indicates LBBB and irregularly irregular rhythm which confirms atrial fibrillation. Also leads I and AVL are (+) and leads II and AVF (-) shows LAD.

Blood tests including CBC, LFT and urinalysis were performed and were normal. However, kidney function test when performed revealed elevated Cr levels 264 $\mu\text{mol/L}$ (ref 53-97 $\mu\text{mol/L}$), elevated urea 33.1 mmol/L (2.1-8.5 mmol/L) and low calcium level 1.71 mmol/L (2.2 – 2.7 mmol/L)

Coagulation profile as follow:

PT 18.2 s (ref 11-12.5s), PTT 47.2 s (ref 25-35s), and INR 1.37 (1.1 or below)

Discussion

Venous thrombosis considered as a disease of aging, with a low rate of about 1 per 10,000 annually before the fourth decade of life, rising rapidly after age 45 years, and approaching 5–6 per 1000 annually by age 80 [4]. Deep vein thrombosis (DVT) refers to the formation of one or more blood clots in one of the body's large veins, most commonly in the lower limbs (e.g., lower leg or calf) [5]. This can cause partial or complete blocking of circulation in the vein, which in some patients leads to pain, swelling, tenderness, discoloration or redness of the affected area, and skin that is warm to the touch. However, approximately half of all DVT episodes produce few, if any, symptoms [6]. For some patients, DVT is an acute episode, but roughly 30 percent of patients suffer additional symptoms, including leg pain and swelling, recurrent skin breakdown, and painful ulcers [7]. In addition, individuals experiencing their first DVT remain at increased risk of later episodes throughout the rest of their lives [8,9]. In a study done by [Albert W Tsai](#), it was found the 8-year rate among those 85 and older at baseline was 13-fold greater than in those aged 45–55, with an absolute rate of 7 per 1000 annually [10] Rates increase sharply after around age 45 years and are slightly higher in men than women in older age [11].

While deep vein thrombosis is a common disease, bilateral deep vein thrombosis considered a rare

entity. In a prospective study, 157 inpatients with clinical suspicion of deep venous thrombosis underwent duplex scan evaluation of the lower extremities. Demographic characteristics, physical examination data, and risk factor information were collected. In all, 57 (36.3%) patients evaluated presented echo graphic evidence of acute deep venous thrombosis. Forty-six individuals presented unilateral thrombosis, and 11 patients presented bilateral disease (19.3% of all thrombosis, 7.0% of all patients). Sensitivity and specificity of clinical examination in finding bilateral thrombosis was 27.2% and 93.3%, respectively. For the risk factors evaluated, active human immunodeficiency virus disease and iliofemoral thrombosis presented an increased risk for bilateral thrombosis ($P = .045$ and $P = .049$, respectively) [12]. Here in our case, the patient had other risk factors like immobility, heart failure and atrial fibrillation, which are considered a reliable risk factor in deep vein thrombosis in general.

Another disease that can cause deep vein thrombosis in young age adults is May-Thurner syndrome. Which was described by May and Thurner in 1957 [13]. The condition typically affects young-aged to middle-aged women, particularly those in the peripartum period, or on oral contraceptives [14]. This syndrome is characterized by abnormal positioning of the right common iliac artery which results in compression on the left common iliac vein, resulting in impeded venous return and a propensity for DVT. The incidence is about 20% though this is likely an underestimation as patients is often initially asymptomatic. In addition, bilateral deep vein thrombosis is considered as one of manifestations of KILT syndrome which is a very rare condition that associates inferior vena cava abnormalities, renal defects and venous thrombosis. These vascular disorders appear in 0.6-2% of patients with cardiovascular events and condition a venous stasis that contributes to the formation of thrombus in the lower limbs [15].

The diagnosis of DVT of the leg can be difficult with clinical findings and history being unreliable. The National Institute of Health and Care Excellence (NICE) had published guidance on the detection and subsequent management of DVT and suggests the incorporation of a clinical prediction score (Wells score), d-dimer test, and venous duplex ultrasound. The use of the two-level DVT Wells score is recommended to estimate the probability of DVT, Patients with a score of 2 points or more should be offered a venous duplex ultrasound scan carried out within 4 hours of being requested. If a venous duplex

ultrasound scan is not available within 4 h of being requested, a D-dimer test and temporary 24 h dose of parental anticoagulation is suggested. In the case

of a low Wells score, a D-dimer test is suggested. D-dimer test is used to rule out DVT and remove the need for more expensive testing [16].

Table 1 Two-level DVT Wells score

Clinical feature	Points
Active cancer (treatment ongoing, within 6 months, or palliative)	1
Paralysis, paresis or recent plaster immobilisation of the lower extremities	1
Recently bedridden for 3 days or more, or major surgery within 12 weeks requiring general or regional anaesthesia	1
Localised tenderness along the distribution of the deep venous system	1
Entire leg swollen	1
Calf swelling at least 3 cm larger than asymptomatic side	1
Pitting oedema confined to the symptomatic leg	1
Collateral superficial veins (non-varicose)	1
Previously documented DVT	1
An alternative diagnosis is at least as likely as DVT	-2
Clinical probability simplified score	Points
DVT likely	2 points or more
DVT unlikely	1 point or less

Anticoagulation therapy is the basis of treatment. Most DVT patients may be managed out patiently with low-molecular-weight heparin or Penta saccharide (fondaparinux). The period of anticoagulation is determined by whether the original incident was idiopathic or caused by a transitory risk factor. Interventions like thrombolysis and the insertion of an inferior vena cava filter are reserved for extreme cases [17,18].

Conclusion

Bilateral DVT in such a patient- with a prewise history of many comorbidities and was newly presented with an acute kidney injury- is difficult in diagnose and treatment plan implementation. This article should be a nucleus for much future research on this topic.

Consent And Ethical Approval

As per university standard guidelines, an Arabic consent and ethical approval form have been collected and preserved by the author.

Competing Interests

The authors have declared that no competing interests exist.

Source of funding

This research did not receive any specific grant from funding agencies in the public, commercial, or not-for-profit sectors

Acknowledgment

The authors wish like to thank The Mutah Research and Audit Society (MRAS) for their supervision and mentoring of the article

References

- Amador Robayna, A., Rodríguez Talavera, J., Ballesta Martínez, B., Falcón Barroso, J., Carrión Valencia, A., Orribo Morales, N., Santacruz Pérez, M., & Monllor Gisbert, J. (2018). Deep Vein Thrombosis: A Rare Cause of Acute Testicular Pain. Case Report: Literature Review. *Urologia internationalis*, 101(1), 117–120.
- PMC, E. (n.d.). Europe PMC. Retrieved July 24, 2022,

3. Mayo Foundation for Medical Education and Research. (2022, June 11). Deep vein thrombosis (DVT). Mayo Clinic. Retrieved July 24, 2022,
4. Silverstein M, Heit J, Mohr D, Petterson T, O'Fallon W, Melton L. Trends in the incidence of deep vein thrombosis and pulmonary embolism: a 25-year population-based study. *Arch Intern Med.* 1998; 158:585–593. [PubMed] [Google Scholar]
5. Piazza G, Goldhaber SZ. Acute pulmonary embolism: part I: epidemiology and diagnosis. *Circulation.* 2006;114(2): e2832. [PubMed] [Reference list]
6. Piazza G, Goldhaber SZ. Acute pulmonary embolism: part II: treatment and prophylaxis. *Circulation.* 2006;114(3): e42–7. [PubMed] [Reference list]
7. Mohr DN, Silverstein MD, Heit JA, Petterson TM, O'Fallon WM, Melton LJ. The venous stasis syndrome after deep venous thrombosis or pulmonary embolism: a population-based study. *Mayo Clin Proc.* 2000;75(12):1249–56. [PubMed] [Reference list]
8. Prandoni P, Lensing AW, Cogo A, Cuppini S, Villalta S, Carta M, et al. The long-term clinical course of acute deep venous thrombosis. *Ann Intern Med.* 1996;125(1):1–7.
9. Heit JA, Silverstein MD, Mohr DN, Petterson TM, O'Fallon WM, Melton LJ 3rd. Predictors of survival after deep vein thrombosis and pulmonary embolism: a population-based, cohort study. *Arch Intern Med.* 1999;159(5):445–53. [PubMed] [Reference list]
10. Tsai AW, Cushman M, Rosamond WD, Heckbert SR, Polak JF, Folsom AR. Cardiovascular risk factors and venous thromboembolism incidence: the Longitudinal Investigation of Thromboembolism Etiology. *Arch Intern Med.* 2002; 162:1182–1189. [PubMed] [Google Scholar]
11. Mary Cushman, MD, MSc. *Semin Hematol.* 2007 Apr;44(2):6269.
12. Ivan B Casella 1, Maria A Bosch, Cláudio R D Sabbag. Incidence and risk factors for bilateral deep venous thrombosis of the lower limbs. 2008
13. May R, Thurner J. The cause of the predominantly sinistral occurrence of thrombosis of the pelvic veins. *Angiology* 1957; 8:419–27 [PubMed] [Google Scholar]
14. Kibbe M, Ujiki M, Goodwin AL, et al. Iliac vein compression in an asymptomatic patient population. *J Vasc Surg* 2004; 39:937–43 [PubMed] [Google Scholar] [Ref list]
15. *J Cardiovasc Transl Res.* 2020 Aug;13(4):629-631.
16. Hansrani V, Khanbhai M, McCollum C. The Diagnosis and Management of Early Deep Vein Thrombosis. *Adv Exp Med Biol.* 2017; 906:23-31.
17. Páramo, J. A., de Gaona, E. R., García, R., Rodríguez, P., & Lecumberri, R. (2007). Diagnóstico y tratamiento de la trombosis venosa profunda [Diagnosis and management of deep venous thrombosis]. *Revista de medicina de la Universidad de Navarra*, 51(1), 13–17.
18. Scarvelis, D., & Wells, P. S. (2006). Diagnosis and treatment of deep-vein thrombosis. *CMAJ: Canadian Medical Association journal = journal de l'Association medicale canadienne*, 175(9), 1087–1092.