

info@mediresonline.org

ISSN: 2836-8657 RESEARCH ARTICLE

Histopathological Characteristics of Breast Lesions in a Tertiary Health Institution in Southwest Nigeria; A 9-year Review

Biswas S.

Consultant Radiologist, Pragathi Teleradiology, India.

*Corresponding Author: Biswas S., Consultant Radiologist, Pragathi Teleradiology, India.

Received Date: 12 December 2022; Accepted Date: 20 December 2022; Published date: 28 December 2022.

Citation: Biswas S. (2022). Histopathological Characteristics of Breast Lesions in a Tertiary Health Institution in Southwest

Nigeria; A 9-year Review. Journal of Surgery and Postoperative Care. 1(1). DOI: 10.58489/2836-8657/005

Copyright: © 2022 Biswas S. Pereira, this is an open-access article distributed under the Creative Commons Attribution License,

Abstract

The breast is affected by several diseases, including developmental, inflammatory, and neoplastic. While benign breast neoplasms are usually more common, breast cancer is the most common nonskin cancer and the leading cause of cancer-related deaths in women after lung cancer in the world.

The review aimed to assess the histopathological diagnosis of breast lesions over a period of 9years Methods: This was a retrospective review of eight hundred and fourteen histopathologic cases of breast lesions accessed through laboratory records of all breast lesions cases seen. The demographic data were obtained, and the patient's histology slides were reviewed. The tumors were classified according to the WHO International Classification of breast tumors and Malignant breast tumors were graded according to the Nottingham grading system. Data were analyzed using SPSS version 25.

The majority of breast cancer cases were seen in patients below 40 years, malignant cases were predominant in older age groups (40-59~years; 57.4%, 60~years) and above; 23.3%) and malignancy was significantly associated with age group, p-value < 0.05. The prevailing neoplasm was Benign type (68.3%) while malignant neoplasm accounted for 30.2% and invasive ductal carcinoma (89.1%) was most prevalent. Moreso, the majority were in grade 2; 152 (76.8%) using the Nottingham grading system. However, the commonest benign neoplasm was fibroadenoma (53.7%) followed by fibrocystic change (20.1%).

Breast lesions are common in this environment. Benign breast neoplasms are commoner than malignant diseases. One in three of every sub-Saharan woman diagnosed with malignant breast lesion may not survive five years post-diagnosis. The prognosis of breast malignancies in sub-Saharan is poor due to late Presentation, ignorance and poverty.

Keywords: breast lesion, histopathology, Ogbomosho, Nigeria

Introduction

Breast cancer is the most common cancer type in women in sub-Saharan Africa, affecting 129,000 women who were newly diagnosed in 2020. In high-income countries, breast cancer has a good prognosis, but in sub-Saharan Africa, survival is considerably lower. In this region, estimates for 5-year survival are near 50%, which implies that 1 in 2 women diagnosed with the disease has died within 5 years after diagnosis, compared with fractions in the USA of 1 in 5 for Black women and 1 in 10 for White women [1].

The annual number of women diagnosed with breast cancer in sub-Saharan Africa is projected to nearly

double by 2040, due to population aging and expansion. This increase will even be larger if lifestyle and fertility changes are factored in. Although not fully understood, changing demography (increasing older population), improving socioeconomic conditions with consequent westernization of lifestyles, delayed childbearing age, low parity, increasing breast health awareness, improving diagnostic capacity, and reporting have been proposed as the rationale for the rising incidence of breast cancer in Nigeria [2]. Breast cancer is thus rightfully considered a public health problem with several screening modalities to detect early breast cancer [2].

Pain, palpable lump, nipple discharge, or lumpiness,

singly or in combination represent the common presentation of breast diseases, while self or clinically detected mass is the most common presentation of breast cancer [1-3]. Hence, a breast lump in a female of any age causes significant anxiety, warranting hospital visits to confirm or exclude breast cancer.

This study reviews the demographic and histopathological characteristics of breast lesions seen at a pathology laboratory of a district hospital in South West Nigeria and compares the findings with similar studies in Nigeria and elsewhere [2-4].

Methods

Study area

The study was carried out at the Department of Morbid Anatomy and Histopathology, Ladoke Akintola University Teaching Hospital located in Ogbomoso North Local Government Oyo State Nigeria. This tertiary health serves Ogbomoso, Oyo town, Oke-Ogun, and the environs.

Study design

This was a retrospective review of histopathologic cases of breast lesions diagnosed at the histopathology department.

Duration of Review

Results

A total number of 814 breast samples were received in the histology department of LAUTECH Teaching Hospital Ogbomoso.

Table I: Twenty-two (2.7%) of the diagnosed patients were male and seven hundred and ninety-two (792: 97.3%) were female and the majority of patients were below 40 years (Male; 72.7%, Female; 58.6%) with most predominant between the ages of 20-39years of age (15:68.2% in male and 382: 48.2% in female) and the mean age was 36.80 ± 15.7 yea

Table I: Demographic profile of breast cancer patients

Age group	Male n (%)	Female n (%)	Total n (%)
< 20 years	1 (4.5)	82 (10.4)	83 (10.2)
20 – 39 years	15 (68.2)	382 (48.2)	397 (48.8)
40 - 59 years	4 (18.2)	245 (30.9)	249 (30.6)
60 years and above	2 (9.1)	83 (10.5)	85 (10.4)
Total	22 (2.7)	792 (97.3)	814
Mean age	32.82 ± 15.0	36.91 ± 15.7	36.80 ± 15.7

Table II: The prevailing neoplasm was Benign type (68.3%) while malignant neoplasm accounted for 30.2% of the reviewed record data. Other nonneoplastic lesions were only 1.5%. (Table II) Moreso, using the Nottigham grading system grade 1; 9 (4.5%), grade 2; 152 (76.8%), grade 3; 35 (17.7%), and grade 4; 2 (1%).

Table II: Pathological characteristics of breast lesion

Characteristic	juency (%)	
Nature of lesion		
Nonneoplastic lesion	1.5)	
Benign neoplasm	(68.3)	
Malignant neoplasm	(30.2)	
Grade Nottingham		
1	5)	
2	(76.8)	
3	17.7)	
4		

The review was done over a 9-year period, from January 2012 to December 2021.

Procedure

Request forms and duplicate copies of histologically diagnosed breast lesions during the study period were retrieved, the demographic and histopathologic collated. The data were corresponding slides were then retrieved and reviewed. However, where such slides were missing or faded, new slides were made from formalin-fixed. paraffin-embedded blocks. Where the above data or slides or blocks could not be found, those were excluded from the study. The tumors were classified according to the World Health Organization International Classification of breast tumors [5]. Malignant breast tumors were graded according to the Nottingham grading system [6].

Data analysis

All data were computed and analyzed using SPSS version 25. Continuous variables were summarized using range and mean ± standard deviation, while categorical variables presented as percentage frequencies were determined using descriptive statistics. Data were displayed using tables and charts.

Histological diagnosis revealed that the predominant malignant breast disease was invasive ductal carcinoma (89.1%), and other forms of carcinoma were seen in a few percentages. *Figure I*.

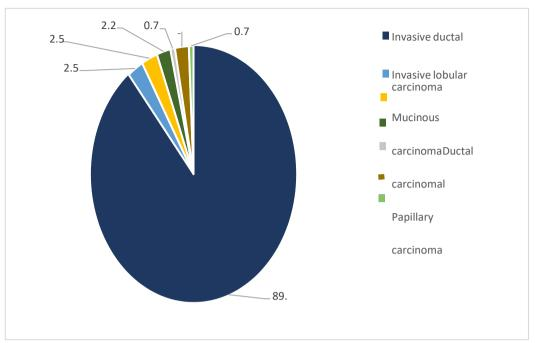

Fig I: Percentage distribution of malignant neoplasms

Table III: The most frequently reported benign neoplasm was fibroadenoma 305(53.7%) followed by fibrocystic change 118(20.1%).

Table III: Frequency distribution of benign neoplasms

Histologic categories and specific subtypes	Frequency (%)	
Nonproliferative epithelial lesions		
Fibrocystic changeTubular adenoma	118 (20.1)	
Lactational adenoma	14 (2.5)	
	6 (1.1)	
Proliferative epithelial lesions without atypia		
Intraductal papillomaSclerosing adenoma	8 (1.4)	
Flat epithelial hyperplasia	8 (1.4)	
	2 (0.4)	
Proliferative epithelial lesions with atypia	· ·	
Atypical ductal hyperplasia	8 (1.4)	
Fibroepithelial tumors		
Fibroadenoma	305 (53.7)	
Benign phyllodes tumor	16 (2.8)	
Mesenchymal tumors		
Lipoma Dermatofibroma	2 (0.4)	
·	1 (0.2)	
Others Dermoid cystsMastitis		
Fat necrosis DermatofibromaStromal fibrosis	3 (0.5)	
Neurofibroma	6 (1.1)	
Adenomyoepithelial adenosis	6 (1.1)	
	2 (0.4)	
	6 (1.1)	
	1 (0.2)	
	2 (0.4)	
Normal residual breast tissue	15 (2.6)	
Tumor of the male breast		
Gynaecomastia	19 (3.3)	
Total	568 (100)	
	· · ·	

Table IV: The majority of breast cancer cases were seen in patients below 40 years, malignant cases were predominant in older age groups (40 - 59 years; 57.4%, 60 years) and above; 23.3%) and malignancy was significantly associated with age group, p-value < 0.05.

Table IV: Breast cancer category by age group of patients.

Age group	Benign n (%)	Malignant n (%)	χ² (p-value)
< 20 years	83 (15.5)	0 (0.0)	276.7 (*<0.0001)
20 - 39 years	342 (63.7)	52 (19.3)	,
40 – 59 years	92 (17.1)	155 (57.4)	
60 years and above	20 (3.7)	63 (23.3)	

^{*}x²: Chi-square statistic, p-value < 0.05 indicates significance

Trend analysis across all age groups showed an increased number of breast cancer cases between 2012 and 2016, a dip between 2017 and 2018, and an upward trend between 2019 and 2021. About one-third (33.5%) of all breast tumour samples were malignant and malignancy increased from 26.3% in 2012 to 42.6% in 2021 (Figure II).

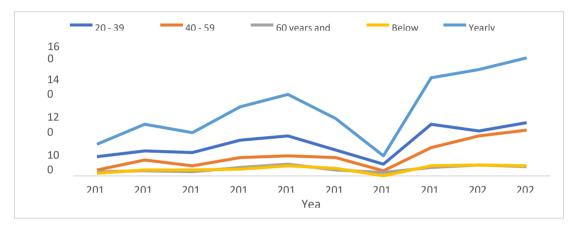

Fig II: Trend of breast cancer cases between 2012 and 2021

From figure III, it was observed that benign lesions are more prevalent than malignant neoplasms without any regular or consistent pattern on yearly basis.

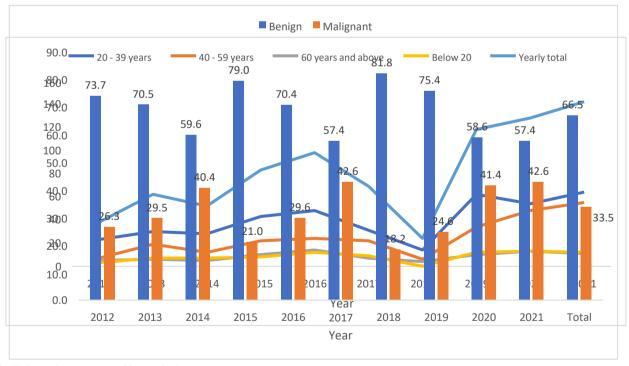

Fig III: Annual percentage of breast lesions.

Discussion

The investigation of breast lesions accounted for 11.5% of the workload in our Pathology unit. This proportion is higher than the 8.1%, 7.1%, and 3.5% reported by Eke et al [7]. in Makurdi, Isah et al [8]. in Sokoto, and Yusufu et al [9]. in Zaria, respectively,

but compares favorably with the 13% reported by Ezike et al.2 Federal Capital Territory Abuja. Our figure is, however, lower than 26% reported by Nwafor and Keshinro in Lagos [10].

Male breast lesions are relatively rare with male breast cancer (MBC), accounting for <0.02% of all

cases [1,2,4]. This study recorded only 19 (3.3%) cases of breast diseases in males, with a striking female-to-male ratio of 33:1.0. Our male affectation rate of 3.3% is congruent with reported rates of 2.0%-3.5% [9,11,12] within Nigeria but was higher than 1.4% reported by Eke et al in Abuja, and 1.3% reported by Ogbuanya et al [13]. However, our finding is consistent with most other series [9,12], gynecomastia (100% n = 19) was the most common lesion seen in males in our study. It is noteworthy that Ibrahim et al [14]. in Kano, and Ogbuanya et al [13]. In Abakaliki, Nigeria, documented MBC as the most common breast disease in males. However, this was contrary to the findings in our study as all the breast lesions received over the period of study among males were all benign.

Fibroadenoma was the single most common entity (37.5%) and the most common BBN (53.7%) in this work. All other recent works [7,9,11] in Nigeria recorded fibroadenoma as the most frequent BBN except Jeje *et al* [15]. who reported fibrocystic change as the most common BBN. The documented percentage proportion of fibroadenoma in selected works across Nigeria ranges from 43.1% to 76.1% [9,12,16], epithelial calcifications, papillary apocrine change, or cysts larger than 0.3 cm [2].

Fibrocystic change, an entity that comprises a group of non-proliferative morphologic changes, is the second most common BBN in our study like other recorded works17,18 in Nigeria, but the report by Jeje et al [15]. highlighted above where it was the most common BBN. It could mimic carcinoma clinically and radiologically due to calcifications and inflammatory changes caused by some of its morphologic elements.2 Other BBNs were relatively rare, individually or as a group in our review, with a frequency similar to other reports [16,18,19].

Comparative to the rate of 3.3% reported in Calabar [20] and 2.3% in Abakaliki [13], it is noteworthy that proliferative lesions (intraductal papilloma, atypical ductal hyperplasia sclerosing adenosis, and flat epithelial hyperplasia) in this study comprised 2.1% of BBNs. These lesions are believed to carry a relative risk for developing invasive breast carcinoma of 1.5% to 2% [2,21]. As with studies across Nigeria.

Malignant breast neoplasm MBNs accounted for 30.2% of all breast diseases reported in this study. The reported proportions of breast carcinoma in Nigerian studies ranged from 21.3% to 44.3% [7,9,12,16,22]. The higher rates reported by Nwafor and Udo, in Uyo (44.3%),10 Ogbuanya *et al.*, in Abakaliki (43.7%) [13], and Eke *et al.*, in Makurdi

(43.6%) [7] are in the minority, and the reason is not immediately apparent. Irabor *et al* [21]. documented an unusually low proportion of 10.6%. This may be due to the design of their study which examined only breast lumps from an arm of their general surgery unit. The carcinomas affected women predominantly in the fifth decade of life at diagnosis. The index age distribution is in conformity with the majority of the documented works in Nigeria [23-25] The peak age of incidence was reported a decade earlier in Makurdi [7] and a decade later in Sokoto [8]. Biologic, genetic, and possibly changing environmental factors may be responsible for the early onset of carcinogenic processes in our women [26].

Invasive ductal carcinoma (89.1%) was the prevalent histologic subtype of breast cancer in our study and this is consistent with previous works around the world [1,2,4,9]. The relatively less aggressive subtypes were fewer with invasive lobular and mucinous carcinoma being a distant second after invasive ductal carcinoma. Breast cancer grade is one of the Category I prognostic factors according to the College of American Pathologists which has demonstrated a reproducible significant correlation with patients' outcomes and utility in their clinical management [27].

Grade II cancers were the most common in this index study (76.8%). This finding mirrors the works of Ezike *et al* [2]. and Mandong *et al* [17]. who reported prevalent Grade II tumors. This finding, however, contrasts with the reported predominance of Grade III cancers by Gogo-Abite *et al* [22]. and Bewtra [19], and the findings by Imam *et al.*28 who reported Grade I tumors as the majority in their study.

Conclusion

Breast lesions in this are common environment. Benign breast neoplasms are commoner than malignant diseases. One in three of every sub-Saharan woman diagnosed with malignant breast lesion may not survive five years postdiagnosis. The prognosis of breast malignancies in sub-Saharan is poor due to late Presentation, ignorance, and poverty.

Therefore, public enlightenment should be intensified which would encourage early presentation. Government should subsidize treatment and improve the health sector

References

 Azubuike SO, Muirhead C, Hayes L, McNally R. Rising global burden of breast cancer: The case of sub-Saharan Africa (with emphasis on Nigeria)

- and implications for regional development: A review. World J Surg Oncol. 2018;16(1):1-13. doi:10.1186/S12957-018-1345-2/FIGURES/7
- Ezike KN, Raphael S, Okwudire-Ejeh IA, Okonkwo DI. Breast lesions in a district hospital: Demographic histopathologic characteristics. Annals of Tropical Pathology. 2020;11(2):113.
- Kumar V, Abbas AK, Aster JC, Cotran RS, Robbins SL (Stanley L. Robbins & Cotran Pathologic Basis of Disease. 10th ed.; 2015.
- Breast Anatomy & Function: Pregnancy, Breastfeeding & Cancer. Accessed November 23, 2022.
- Tan PH, Ellis IO. Myoepithelial and epithelialmyoepithelial, mesenchymal and fibroepithelial breast lesions: Updates from the WHO Classification of Tumours of the Breast 2012. J Clin Pathol.
- Nottingham Score for Breast Cancer | OncoLink. Accessed November 23, 2022.
- Eke BA, Ojo BA, Akaa PD, Ahachi CN, Soo C, Adekwu A. The Spectrum of Breast Diseases in Nigeria North Central: A Histopathological Survey. J Adv Med Pharm Sci. 2017;13(3):1-6. doi:10.9734/JAMPS/2017/32384
- Rt I, Sm S, At M, Oo O, Om M. Analysis of Female Breast Biopsies in Usmanu Danfodiyo University Teaching Hospital (UDUTH) Sokoto, Nigeria; A TenYear Retrospective Study. IOSR Journal of Dental and Medical Sciences (IOSR-JDMS) e-ISSN. 8(4):55-58. Accessed November 23, 2022.
- 9. Yusufu L, Odigie V, Mohammed A. Breast masses in Zaria, Nigeria. Ann Far Med. 2004;2(1):13-16. Accessed November 23, 2022.
- Nwafor C, Keshinro S. The Pathology of Breast Biopsies in a Sample of Nigerian Patients: Review and Analysis. Annals of African Surgery. 2015;12(2). doi:10.4314/aas.v12i2.
- Ezeome EB, Emegoakor CD, Chianakwana GU, Anyanwu S. The Pattern of Male Breast Cancer in Eastern Nigeria: A 12-Year Review. Nigerian Medical Journal. 2010;51(1).
- Ahmed A, Ukwenya Y, Abdullahi A, Muhammad
 Management and Outcomes of Male Breast
 Cancer in Zaria, Nigeria. Int J Breast Cancer.
 2012; 2012:1-6.
- Ugwu-Olisa OA, Nnamdi AS, Gregory NC, Festus
 Clinicopathologic study of breast lumps in Abakaliki, South Eastern Nigeria. Asian J Med Sci. 2016;7(3):58-64.

- Yusuf I, Atanda A, Umar A, et al. Cancer in Kano, Northwestern Nigeria: A 10-year update of the kano cancer registry. undefined. Published online 2017.
- Jeje EA, Mofikoya BO, Oku YE. Pattern of breast masses in Lagos: a private health facility reviews of 189 consecutive patients. Nig Q J Hosp Med. 2010;20(1):38-41.
- 16. Sahabi S, Abdullahi K. Histopathological review of male breast cancer in Sokoto, Nigeria. undefined. Published online 2017.
- Mandong B, Emmanuel I, Vandi K, Yakubu D. Triple negative breast cancer at the Jos University Teaching Hospital. Annals of Tropical Pathology. 2017;8(1):20.
- Usman A, Iliyasu Y, Atanda A. Molecular subtyping of carcinoma of the female breast in a tertiary teaching hospital in Northern Nigeria. Annals of Tropical Pathology. 2019;10(1):20.
- 19. Bewtra C. Clinicopathologic Features of Female Breast Cancer in Kumasi, Ghana. Int J Cancer Res. 2010;6(3):154-160.
- Ebughe GA, Ugbem TI, Ushie DE, Effewongbe S, Udosen JE, Umoh MS. Prevalence of Benign Breast Lesions, Epithelial Proliferations with or without Atypia in Calabar-A Retrospective Review. Int J Trop Dis Health. Published online July 8, 2019:1-7.
- 21. An audit of 149 consecutive breast biopsies in Ibadan, Nigeria. Accessed November 23, 2022.
- 22. Gogo-Abite M, Nwosu SO. Histopathological characteristics of female breast carcinomas seen at the University of Port Harcourt Teaching Hospital, Port Harcourt Nigeria. NigerJ Med. 2005;14(1):72-76.
- Jedy-Agba E, Curado MP, Ogunbiyi O, et al. Cancer incidence in Nigeria: a report from population-based cancer registries. Cancer Epidemiol. 2012;36(5):271-278.
- 24. Adesunkanmi ARK, Lawal OO, Adelusola KA, Durosimi MA. The severity, outcome and challenges of breast cancer in Nigeria. Breast. 2006;15(3):399-409.
- Afolayan E, Ibrahim O, Ayilara G. Cancer Patterns in Ilorin: An Analysis Of Ilorin Cancer Registry Statistics. Tropical Journal of Health Sciences. 2012;19(1).
- 26. Parsa N. Environmental Factors Inducing Human Cancers. Iran J Public Health. 2012;41(11):1. Accessed November 25, 2022.
- 27. Henson DE, Chu KC, Levine PH. Histologic

- grade, stage, and survival in breast carcinoma: comparison of African American and Caucasian women. Cancer. 2003;98(5):908-917
- 28. Ibrahim IM, Iliyasu Y, Mohammed AZ. Histopathological review of breast tumors in Kano, Northern Nigeria. Sub-Saharan African Journal of Medicine. 2022;2(1):47.